

IMAGES

in
PAEDIATRIC
CARDIOLOGY

June 2008 (35)

- ▶ **Baloria A, Vinayak S, Arora R, Mishra S. Unusual echocardiographic finding leading to diagnosis of pulmonary sequestration. Images Paediatr Cardiol 2008;35:1-5**
- ▶ **Galal MO, Turkistani H, Sultan A. Change of size and type of patent ductus arteriosus in a one year old infant during routine echocardiographic study. Images Paediatr Cardiol 2008;35:6-10**
- ▶ **Pillekamp F, Hannes T, Koch D, Brockmeier K, Sreeram N, Transcatheter closure of symptomatic aortopulmonary window in an infant. Images Paediatr Cardiol 2008;35:11-17**

© Images in
Paediatric Cardiology
(1999-2008)



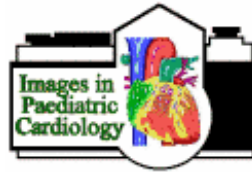

www.impaedcard.com